1



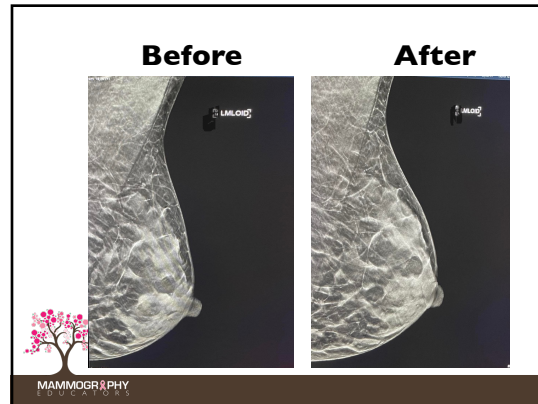

2



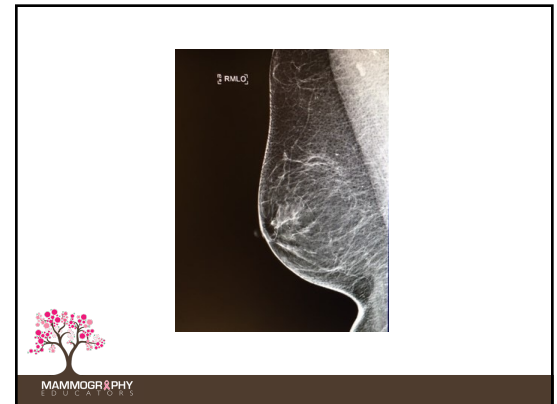

3



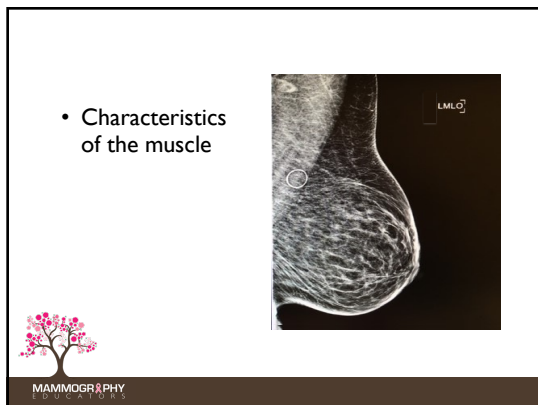

4



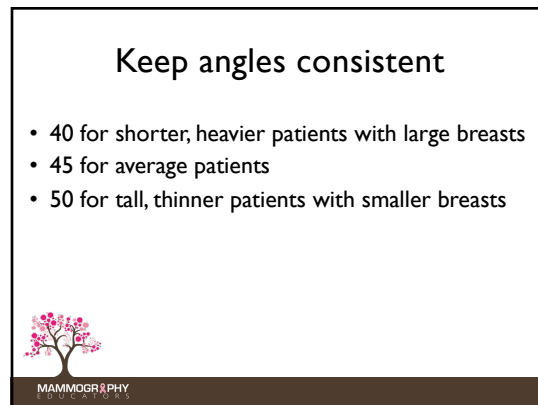

5



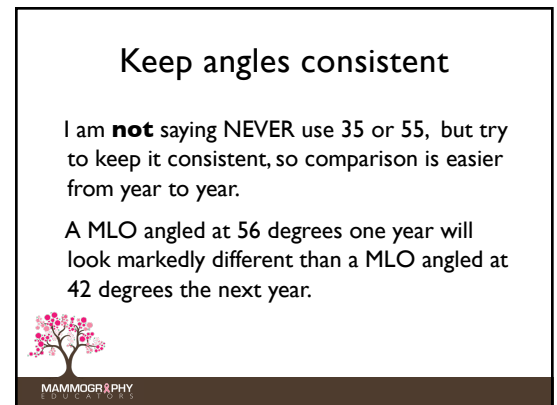

6



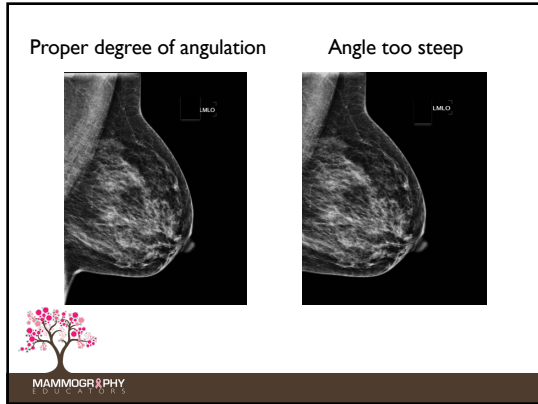

7



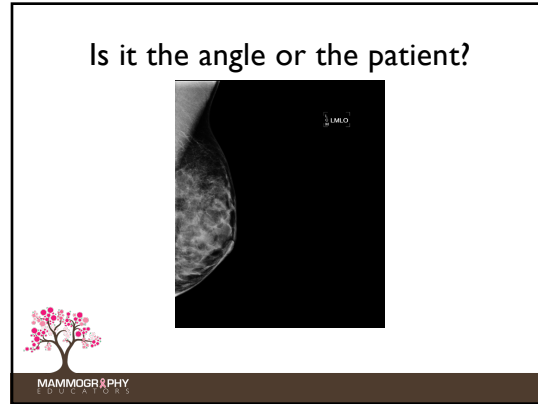

8



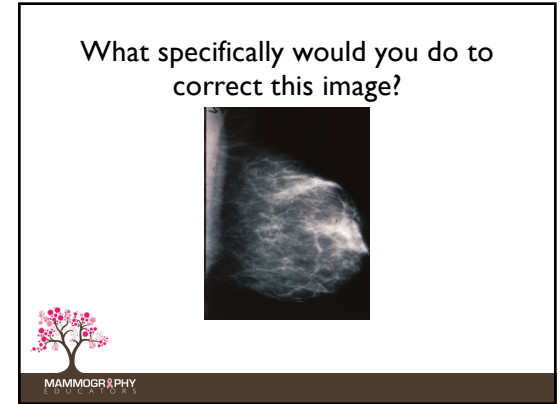

9



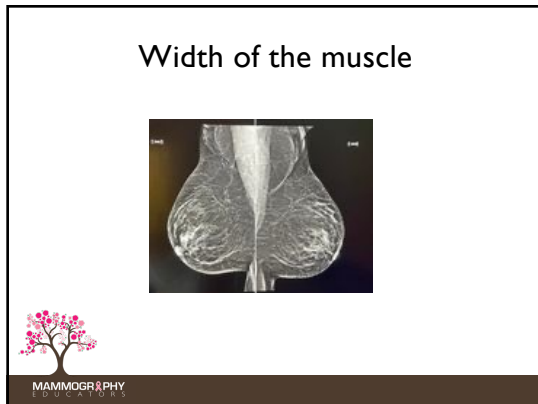

10

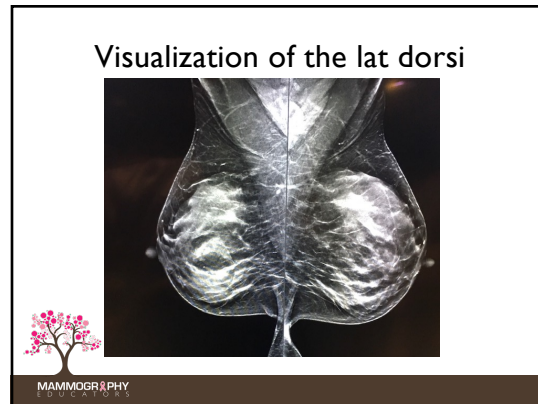

11

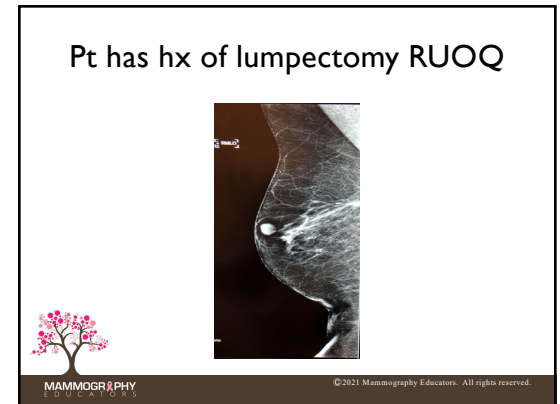

12

Normal placement of the IR just anterior to the latissimus dorsi



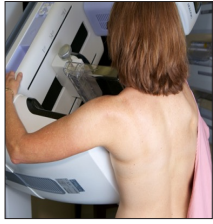

13



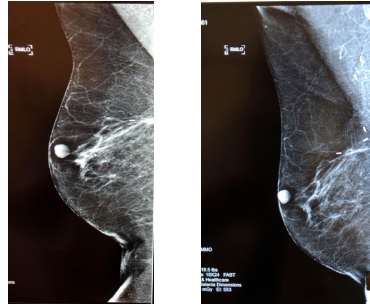

© 2021 Mammography Educators. All rights reserved.

14

Is it the height of the IR or the patient?



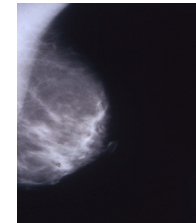

15

No IMF

IMF



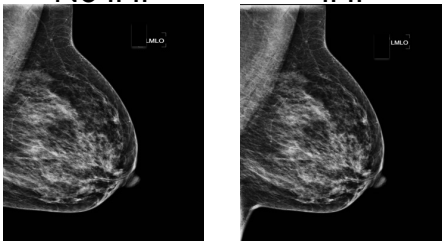

16



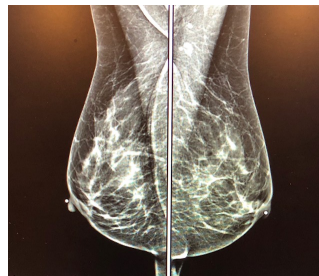

17



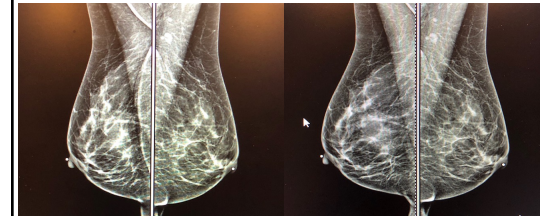

18



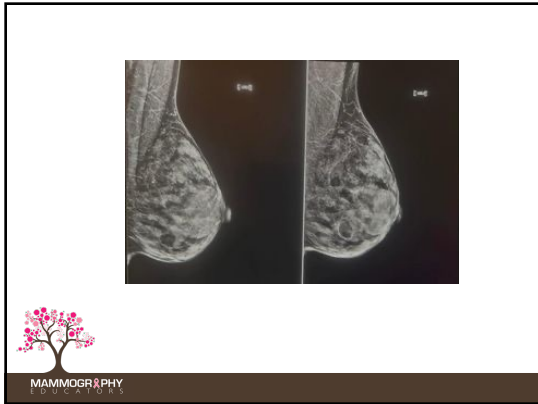

19



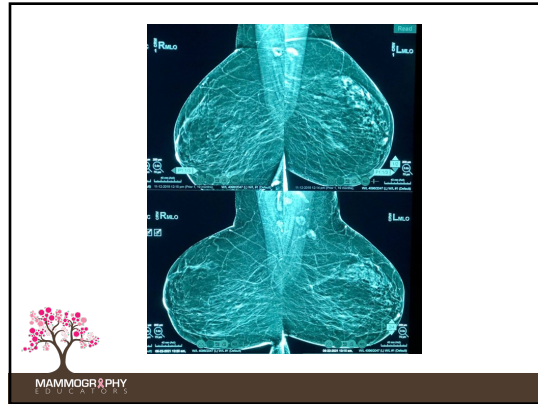

20



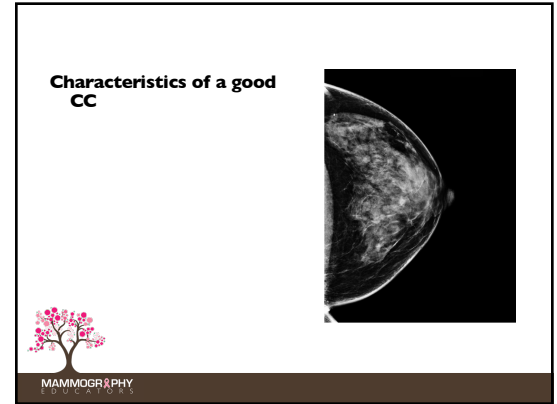

21



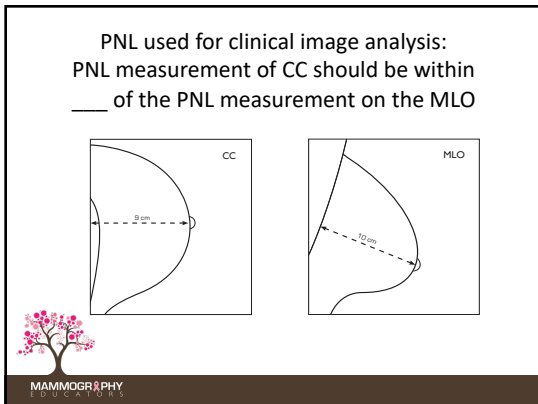

22